Echo in Life Support

Using point of care ultrasound intra-arrest

Caladrius Press

Obtain the Subcostal / Subxiphoid view **plus one other view**:

- Apical four chamber (A4C) view
- Parasternal Short Axis (PSAX) view
- Parasternal Long Axis (PLAX) view

Record a short video during a pause in CPR, then step away to analyze it.



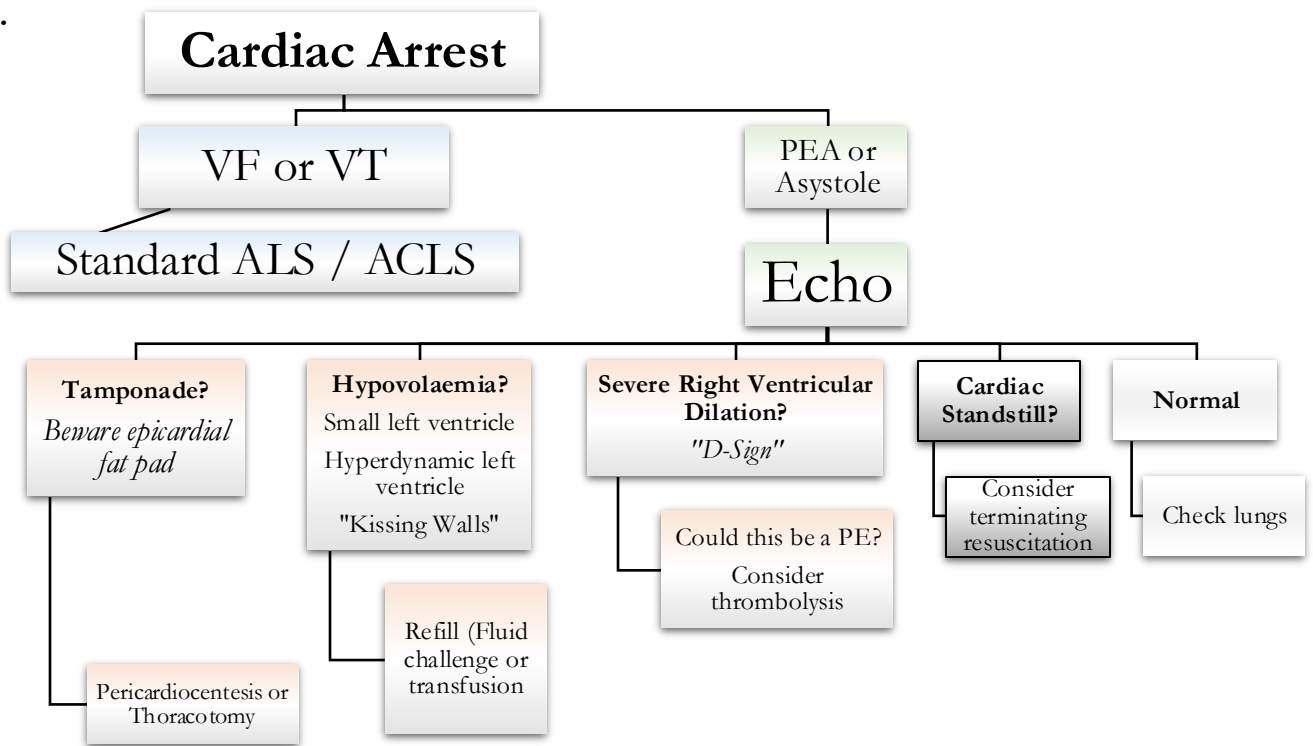

SUBCOSTAL



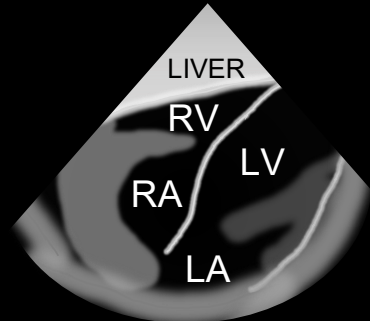

A4C



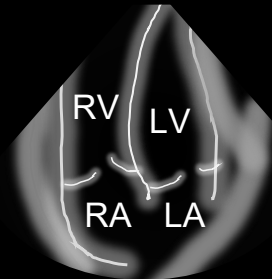

PLAX



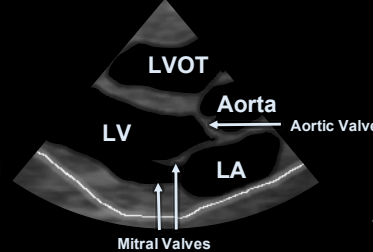

PSAX



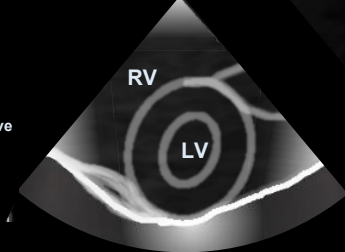

Austere & Prehospital Ultrasound Training



Available:
Amazon.co.uk



Available:
Amazon.com



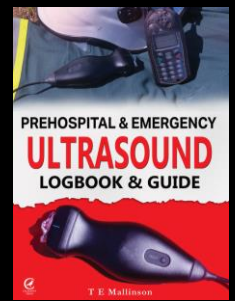

©2025 Mallinson and CoROM